Interesting Image / İlginç Görüntü



## Multiple intercostal nerve sheath cysts located at costovertebral angle in bilateral hemithorax

Her iki hemotoraksta kostovertebral açıya yerleşmiş çok sayıda interkostal sinir kılıfı kisti

Tevfik İlker Akçam<sup>1</sup>, Ayşe Gül Ergönül<sup>1</sup>, Önder Kavurmacı<sup>2</sup>, Kutsal Turhan<sup>1</sup>

Institution where the research was done: Ege University School of Medicine, Izmir, Turkey

Author Affiliations: <sup>1</sup>Department of Thoracic Surgery, Ege University School of Medicine, Izmir, Turkey <sup>2</sup>Department of Thoracic Surgery, Bozyaka Training and Research Hospital, Izmir, Turkey

Neurogenic tumors arising from nerve tissues may be located on the posterior mediastinum.<sup>[1,2]</sup> This study presents the case of an asymptomatic male patient who presented with multiple bilateral mediastinal lesions of different sizes that were radiologically similar to neurogenic tumors. After a histopathological examination, the lesions were identified as "edematous nerve tissue".

A 41-year-old asymptomatic male patient was evaluated by computed tomography prior to an appendectomy, revealing multiple bilateral, paravertebral, and uniformly limited lesions (Figure 1-d). The largest lesion was  $3.4 \times 2.2$  cm and all lesions were found to have a cystic structure in magnetic resonance imaging (Figure 1e) and to be non-metabolic in positron emission tomography. Multiple cystic lesions, ranging in size from 1 cm to 4 cm and located at the 3-7 costal vertebral angles were detected on video-assisted thoracoscopic exploration of the right hemithorax (Figure 1f). Cyst fluid was aspirated and lesions with diameters of 3-cm and 4-cm were fully excised. Thoracic drainage was terminated on the third day and the patient was discharged. A histopathological examination revealed the cyst fluid to be benign, and the cysts, which were fully excised, were composed of edematous nerve tissue.

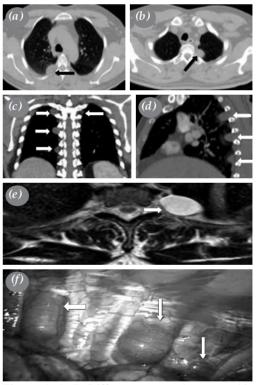

Figure 1. (a-d) Different computed tomographic images of the lesions. (e) Magnetic resonance imaging section. (f) Peroperative view.

Correspondence: Önder Kavurmacı, MD. Ege Üniversitesi Tıp Fakültesi Göğüs Cerrahisi Anabilim Dalı, 35100 Bornova, İzmir, Turkey. Tel: +90 232 - 390 49 19 e-mail: doctor\_onder@hotmail.com

Cite this article as:

Akçam Tİ, Ergönül AG, Kavurmacı Ö, Turhan K. Multiple intercostal nerve sheath cysts located at costovertebral angle in bilateral hemithorax. Turk Gogus Kalp Dama 2019;27(2):259-260

©2019 All right reserved by the Turkish Society of Cardiovascular Surgery.

Received: July 06, 2018 Accepted: November 17, 2018 Published online: April 24, 2019

## **Declaration of conflicting interests**

The authors declared no conflicts of interest with respect to the authorship and/or publication of this article.

## Funding

The authors received no financial support for the research and/or authorship of this article.

## REFERENCES

- 1. Cansever L, Kocaturk CI, Cinar HU, Bedirhan MA. Benign posterior mediastinal neurogenic tumors: results of a comparative study into video-assisted thoracic surgery and thoracotomy (13 years' experience). Thorac Cardiovasc Surg 2010;58:473-5.
- Topdağ S, Cangel U, Korkmaz AA, Kaynak MK, Beşirli K, Bozkurt K, et al. Dumbbell neurogenic tumors of posterior mediastinum. Turk Gogus Kalp Dama 1999;7:63-6.