Case Report / Olgu Sunumu

Repair of Gerbode defect and aortic neocuspidization by using bovine pericardium in aortic valve endocarditis

Aort kapak endokarditinde Gerbode defektinin ve aortik neokuspidizasyonunun sığır perikardı kullanımı ile tamiri

Mehmet Ali Şahin¹, Mehmet Yokuşoğlu², Erkan Kuralay¹, Özal Ertuğrul¹

¹Department of Cardiovascular Surgery, A Life Hospital, Ankara, Türkiye ²Department of Cardiology, A Life Hospital, Ankara, Türkiye

ABSTRACT

Aortic valve endocarditis may be destructive and cause an acquired Gerbode-type defect. The use of biological material in the closure of the Gerbode defect and reconstruction of the aortic valve is essential for both early and long-term survival. Herein, we present a 62-year-old male patient whose Gerbode defect was repaired with bovine pericardium. Additionally, the aortic valve was reconstructed by using bovine pericardium with Ozaki neocuspidization technique.

Keywords: Aortic valve endocarditis, bovine pericardium, Gerbode defect, Osaki technique.

The Gerbode defect is usually congenital and rarely presents as an acquired defect due to a complication of endocarditis, myocardial infarction, trauma, or after previous cardiac surgery. Prifti et al.^[1] reported 25 cases with an acquired Gerbode defect without previous cardiac surgery, and endocarditis was the main causative factor in 22 of these patients. Primary aim during surgery of aortic valve endocarditis is debridement of all infected tissue and reconstruction of all heart anatomy by using biologic materials.^[2] Herein, we report Gerbode defect closure and Ozaki-type aortic valve neocuspidization with bovine pericardium in aortic valve endocarditis.

ÖZ

Aort kapak endokarditi oldukça destrüktif olabilir ve edinilmiş Gerbode tip defekte yol açabilir. Gerbode defektinin kapatılması ve aort kapak rekonstrüksiyonunda biyolojik materyalin kullanılması erken ve geç dönem sağkalımda oldukça önemlidir. Bu makalede, Gerbode defekti siğir perikardı ile tamir edilen 62 yaşında bir erkek hasta sunuldu. Ek olarak aort kapağı Ozaki neocuspidizasyon tekniği ile sığır perikardı kullanılarak rekonstrükte edildi.

Anahtar sözcükler: Aort kapak endokarditi, sığır perikardı, Gerbode defekt, Osaki tekniği.

CASE REPORT

A 62-year-old caucasian male was referred to our clinic for fever, severe dyspnea, fatigue, a mass in the right atrium just above the tricuspid valve attached to the interatrial septum, and severe aortic valve stenosis. Prior to referral, the patient was admitted to another hospital for left hemiplegia, and a stent was placed into the right middle cerebral artery. C-reactive protein, white blood cell count, and erythrocyte sedimentation rate were elevated. *Escherichia coli* was yielded in blood cultures. Severe aortic stenosis due to calcific and edematous aortic cusps and Gerbode-type defect were found in intraoperative transesophageal

Received: September 27, 2021 Accepted: December 01, 2021 Published online: April 25, 2022

Correspondence: Erkan Kuralay, MD. A Life Hastanesi Kalp ve Damar Cerrahisi Bölümü, 06790 Etimesgut, Ankara, Türkiye.

Tel: +90 533 - 230 96 56 e-mail: erkanece2000@yahoo.com

Cite this article as:

Şahin MA, Yokuşoğlu M, Kuralay E, Ertuğrul Ö. Repair of Gerbode defect and aortic neocuspidization by using bovine pericardium in aortic valve endocarditis.

Turk Gogus Kalp Dama 2022;30(2):264-266

©2022 All right reserved by the Turkish Society of Cardiovascular Surgery.

This is an open access article under the terms of the Creative Commons Attribution-NonCommercial License, which permits use, distribution and reproduction in any medium, provided the original work is properly cited and is not used for commercial purposes (http://creativecommons.org/licenses/by-nc/4.01).

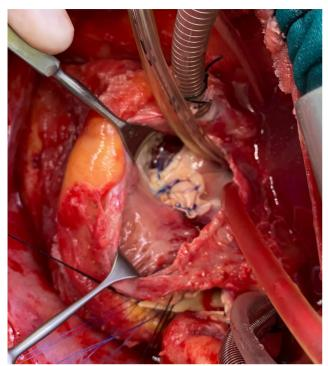

Figure 1. Necrotic materials around the Gerbode defect and aortic valve were completely debrided. The Gerbode-type defect was closed by using bovine pericardium with bovine pericardium pledgeted sutures.

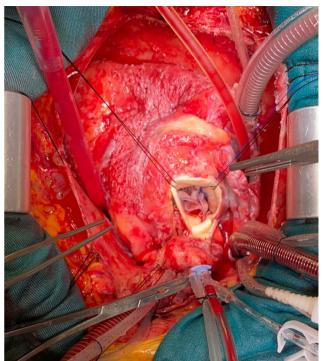

Figure 2. Neocuspidization was performed using the Ozaki technique. Bovine pericardium was used for cusp material as the autologous pericardium was not suitable due to previous pericarditis.

echocardiography (TEE). The aortic valve area was 0.7 cm² and the transvalvular gradient was 75 mmHg. Median sternotomy was performed. The pericardium was thickened and inflamed. Ascending aorta and bi-caval cannulation were done. Aortotomy was done, and cusps were removed. All necrotic tissues beneath the right noncoronary commissures were debrided. Right atriotomy was done, and necrotic tissues around the Gerbode defect were removed. Eight 4-0 Prolene small bovine pericardium pledgeted sutures (Edwards Lifesciences Corp., Irvine, CA, USA) were placed around the Gerbode defect. These sutures were passed from the tailored bovine pericardium patch and tied (Figure 1). Ozaki technique was decided for the aortic valve. The sizing of each cusp was done. One size larger cusps were used for right and noncoronary cusps since we intended to take deep safety sutures around the defect. The cusps were tailored from bovine pericardium. The left coronary cusp was continuously sutured as in the Ozaki technique. Right and noncoronary cusps were sutured using 4-0 bovine pericardium pledgeted U-type sutures. Some of these sutures passed from the right atrium through the patch for the right side of the noncoronary cusp and the left

side of the right cusp to secure the suture. U-sutures were ligated (Figure 2). Then aortotomy and right atriotomy were closed. Complete heart block was detected, and pacing was done. Postoperative TEE revealed no residual Gerbode defect and mild aortic insufficiency (Video 1). The postoperative course was uneventful. A permanent pacemaker was placed on the postoperative 15th day. Antibiotic treatment was administered for four weeks. Patients were discharged on the postoperative 31st day.

DISCUSSION

Endocarditis affecting the aortic valve combined with abscess formation is particularly challenging to treat and requires aggressive diagnostic and therapeutic approaches due to its severe complications, such as heart block, destruction of intervalvular fibrosa involving the mitral valve, fistula to other cardiac chambers, aortic pseudoaneurysm formation, and extrinsic compression of coronary arteries. Kirali et al.^[3] reported the mortality rate for native aortic valve endocarditis and prosthetic valve endocarditis as 40.7% and 66.6%, respectively. The Gerbode defect may be caused by aortic valve endocarditis.^[1,2,4]

The primary objective for endocarditis is to remove all necrotic and infected tissues and restore functional anatomy. Prosthetic valves or homografts are used for aortic valve competency. Prosthetic valve replacement after massive debridement of necrotic/infected tissues still has high postoperative mortality. Homografts are not available in most cardiac centers. Ozaki et al.^[5] designed the neocuspidization technique, which is available for endocarditis. Ngo et al.[6] utilized the Ozaki technique by using autologous pericardium for bicuspid aortic valve endocarditis with annular abscess. Biological materials are crucial for surgical repair in all types of endocarditis. We used bovine pericardium for the patch, cusp, and pledgeted sutures as the autologous pericardium was inflamed. We think that careful attention should be given to cusps size since deep and secure sutures may disorientate the cusp, causing the height of the tailored cusp to be short. We used one size larger cusps for right and noncoronary cusps. Single and continuous sutures may also be another issue. Loosening of the suture may cause massive aortic insufficiency. We have placed pledgeted U-type sutures to avoid this complication.

In conclusion, aortic valve reconstruction surgery using autologous pericardium by the Ozaki procedure is a good option for patients with infective endocarditis. For those with an aortic annular abscess, the use of bovine pericardium treated with glutaraldehyde to close the abscess is a way to avoid the use of foreign material.

Patient Consent for Publication: A written informed consent was obtained from the patient.

Data Sharing Statement: The data that support the findings of this study are available from the corresponding author upon reasonable request.

Author Contributions: M.A.Ş., the whole study process; M.Y., study design and echocardiographic measurements; E.K., the whole study process; Ö.E., study design.

Conflict of Interest: The authors declared no conflicts of interest with respect to the authorship and/or publication of this article.

Funding: The authors received no financial support for the research and/or authorship of this article.

REFERENCES

- Prifti E, Ademaj F, Baboci A, Demiraj A. Acquired Gerbode defect following endocarditis of the tricuspid valve: A case report and literature review. J Cardiothorac Surg 2015;10:115.
- Dores H, Abecasis J, Ribeiras R, Neves JP, Mendes M. Uncommon acquired Gerbode defect following extensive bicuspid aortic valve endocarditis. Cardiovasc Ultrasound 2012;10:7.
- 3. Kirali K, Sarikaya S, Ozen Y, Sacli H, Basaran E, Yerlikhan OA, et al. Surgery for aortic root abscess: A 15-year experience. Tex Heart Inst J 2016;43:20-8.
- 4. David TE, Regesta T, Gavra G, Armstrong S, Maganti MD. Surgical treatment of paravalvular abscess: Long-term results. Eur J Cardiothorac Surg 2007;31:43-8.
- Ozaki S, Kawase I, Yamashita H, Uchida S, Nozawa Y, Matsuyama T, et al. Aortic valve reconstruction using selfdeveloped aortic valve plasty system in aortic valve disease. Interact Cardiovasc Thorac Surg 2011;12:550-3.
- 6. Ngo HT, Nguyen TT, Nguyen HC, Camilleri L, Thanh LN, Doan HQ. Bicuspid reconstruction surgery in a patient suffering from aortic valve infective endocarditis with annular abscess using Ozaki's procedure: A case report. Int J Surg Case Rep 2020;76:266-9.

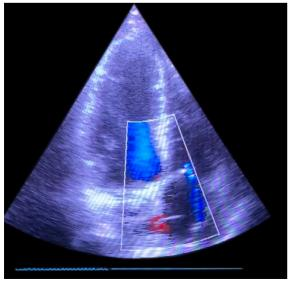

Supplemental Video 1. Echocardiographic examination on the postoperative 30th day showing good aortic valve function and no residual shunt from the repaired Gerbode defect.