REVIEW / DERLEME

Pulmonary sleeve resection complications and management

Pulmoner sleeve rezeksiyon komplikasyonları ve yönetimi

Yusuf Kahya⁽⁾, Cabir Yüksel⁽⁾

Department of Thoracic Surgery, Ankara University Faculty of Medicine, Ankara, Türkiye

ÖΖ

ABSTRACT

In tumors involving the central airway or vascular structures, achieving local control and preserving pulmonary function can be possible with a pulmonary sleeve resection. In this section, complications and management of pulmonary sleeve resections are discussed.

Keywords: Bronchoplasty, complications, pulmonary sleeve resection.

In centrally located tumors, achieving local control and preserving pulmonary function can be possible with a sleeve resection (SR). If the standard pneumonectomy and lobectomy are unable to ensure complete tumor resection, resection of carina or main bronchus may be necessary (Figures 1 and 2). Historically, considering that patients have poor cardiopulmonary reserve, SRs were an alternative to pneumonectomy. Even in patients who have no cardiopulmonary limitations, lung-sparing procedures have shown to be favorable compared to pneumonectomy, when it is anatomically feasible. However, specific complications associated with SRs are more common than standard lung resections.^[1] Since technical information was given in the previous sections, only risk factors and complications are summarized in this section.

Indications

Sleeve resections are procedures characterized by circular resection of the airway and/or vessels followed by end-to-end anastomosis of the remaining airway and/or vessels. Since SRs are parenchyma-sparing surgeries, these resections are most often used in patients with low cardiopulmonary functions. Even Santral hava yolu veya vasküler yapıları tutan lokal kontrolü sağlamak ve akciğer fonksiyonunu korumak pulmoner sleeve rezeksiyon ile mümkün olabilmektedir. Bu bölümde, pulmoner sleeve rezeksiyon komplikasyonları ve yönetimi tartışıldı.

Anahtar sözcükler: Bronkoplasti, komplikasyon, pulmoner sleeve rezeksiyon.

in patients who have no cardiopulmonary limitations, SRs have been shown to be favorable compared to pneumonectomy in anatomically feasible cases, as postoperative morbidity and mortality risk of SRs is lower than pneumonectomy. Sleeve resection can be performed for either benign or malignant central tumors such as carcinoid tumors, non-small-cell lung cancer (NSCLC) or adenomas.^[2,3]

Risk factors

Since bronchoplastic procedures are more demanding, there is an increased risk of complications compared to standard pneumonectomy or lobectomy. With attention to the technical details, these complications can be minimized. Similar to all other surgical procedures, to avoid complications, patients should be selected accordingly, also surgical tenets and potential pitfalls of this particular operation should be considered. First step to prevention of possible complications is to eliminate systemic and local risk factors. Overall, it is better to prevent complications first. Some of the known risk factors are chronic corticosteroid use, active smoking, active tuberculosis, pneumonia, anticipated need for prolonged

Corresponding author: Yusuf Kahya. E-mail: dr.yusufkahya@hotmail.com

Doi: 10.5606/tgkdc.dergisi.2023.24898

Received: March 22, 2023 Accepted: April 03, 2023 Published online: April 25, 2023 Cite this article as: Kahya Y, Yüksel C. Pulmonary sleeve resection complications and management. Turk Gogus Kalp Dama 2023;31(Suppl 1):S54-S61. doi: 10.5606/tgkdc.dergisi.2023.24898.

©2023 All right reserved by the Turkish Society of Cardiovascular Surgery.

 \odot \odot

This is an open access article under the terms of the Creative Commons Attribution-NonCommercial License, which permits use, distribution and reproduction in any medium, provided the original work is properly cited and is not used for commercial purposes (http://creativecommons.org/licenses/by-nc/4.0/).

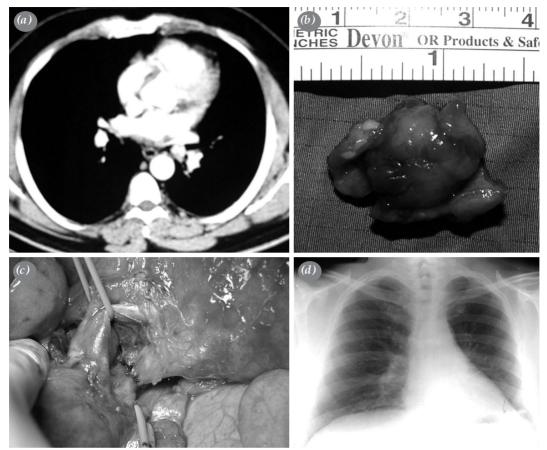

Figure 1. The patient who underwent partial bronchoplasty due to a carcinoid tumor located in the upper lobe-lower lobe separation carina of the left lung; (a) Preoperative thoracic computed tomography mediastinal window view, (b) specimen image, (c) intraoperative view after bronchoplasty was completed, (d) postoperative posterior-anterior chest radiography image.

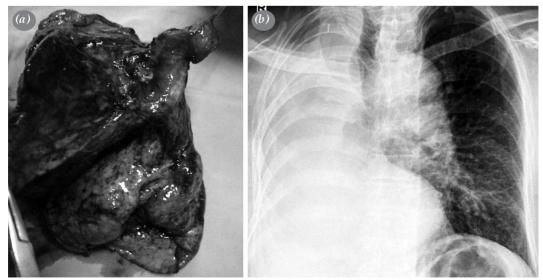

Figure 2. The patient who underwent sleeve right pneumonectomy due to a squamous cell lung carcinoma; (a) Surgical specimen and (b) posterior-anterior chest radiography at the postoperative eighth year.

postoperative mechanical ventilation, neoadjuvant and adjuvant therapy, diabetes mellitus, malnutrition/ hypoalbuminemia, elderly patients (>60 years of age), preoperative anemia, compromised pulmonary function (e.g., chronic obstructive pulmonary disease [COPD], low forced expiratory volume in 1 sec [FEV1], and low diffusing capacity of the lungs for carbon monoxide [DLCO]), postoperative empyema, requirement of blood transfusions, prolonged usage of chest tube drainage, tumor positive bronchial margin, and devascularization of bronchus.^[4]

Suture technique of the anastomosis

Since the information about the suture technique was given in the previous sections, only the relationship between the suture technique and complications is summarized in this section. Postoperative airway complications can be significantly reduced by the use of absorbable monofilament materials instead of non-absorbable materials. There is no established standard practice regarding the suture technique of the anastomosis. However, SRs can be performed with end-to-end bronchial anastomosis using the continuous suture technique with a low postoperative complication rate.^[5,6]

Complications

Procedure-specific complications after SRs are mostly related to airway anastomosis and include the development of bronchopleural fistulas (BPFs), bronchovascular fistulas (BVFs), benign anastomotic strictures, and local tumor recurrence at the anastomotic line (Table 1).^[7-9]

Early mortality is often caused by acute respiratory distress syndrome (ARDS) or pneumonia, whereas late mortality is almost exclusively linked to anastomotic complications. The postoperative mortality and overall morbidity rates of bronchial SRs range from 1.5 to 11% and 11 to 51, respectively (Table 2). These complications will be discussed respectively.

Bronchial stenosis and dehiscence

Atelectasis is one of the most common complications after bronchoplastic procedures. If

aeration is supplied, atelectasis can be solved by removal of the secretions through bronchoscopy or physiotherapy. In the majority of cases, it is a minor problem and can be solved by the bronchoscopy and respiratory physiotherapy. The other reason may be an unsuccessful anastomosis. In this case, redo surgery and anatomical resection seem to be the only solution.^[10]

Bronchoscopy should be performed to evaluate healing of the anastomosis in the postoperative period. Even if the anastomosis is intact, stenosis may develop in the late period. Benign strictures or stenosis, including suture granuloma formation, are the result of ischemia at the anastomosis site, leading to scar formation with an insidious onset.^[11] Anastomotic strictures occur at a rate of 2.5 to 7.5% and 0 to 15.1% of the carinal resections and patients undergoing SR, respectively.^[12-41]

Bronchoscopic debridement and recurrent bronchoscopic dilatations are applied in the management of excessive granulation tissue and fibrotic strictures (Figure 3).^[10]

Bronchial stents have a limited application for stenosis following SRs. If dehiscence, partial separation, or frank necrosis is revealed through bronchoscope inspection of the anastomosis; a surgical intervention is mandatory. In this case, completion pneumonectomy should be considered. If the patient's pulmonary function capacity is not suitable for pneumonectomy, repair should be attempted. The greatest chance of success without fatal complications can be provided by wrapping the anastomosis with a pedicled omentum flap or a healthy muscle tissue.^[21]

Bronchopleural fistula

The development of BPF is one of the most important complications. It develops in 3.8 to 21.6% and 0 to 8.1% of patients undergoing carinal resections and after SR, respectively.^[12,16-43] If BPF is suspected, bronchoscopic evaluation is required. If a small fistula is seen on bronchoscopy, conservative treatment should be the first approach. Conservative treatment includes antibiotic therapy, drainage and irrigation. Thus, the

Table 1. Postoperative complications of pulmonary sleeve resections

Some early complications	Some late complications
Pneumonia	• Local tumor recurrence (for lung cancer)
Atelectasis requiring bronchoscopy	Bronchial anastomotic stenosis, strictures
Bronchial anastomotic dehiscence	• Bronchopleural fistula (BPF)
Post-pneumonectomy pulmonary edema	Bronchovascular fistula (BVF)
• Acute respiratory distress syndrome (ARDS)	

Table 2. Summary of complications after carinal and sleeve resections in published surgical series with (n>50)

AuthorYearCarinal resectionTedder et al., 112 Tedder et al., 113 1992Mitchell et al., 113 1992Mitchell et al., 103 2001Porhanov et al., 1161 2005Regnard et al., 1161 2005de Perrot et al., 1131 2006Roviaro et al., 1191 2013Sezer et al., 1191 2013Sezer et al., 1201 2013Blatter et al., 1211 2018Sideve lobectomy2020Blatter et al., 1211 2018Cadder et al., 1221 1992Kawahara et al., 1221 1996Leard et al., 1231 1996	п	Mortality	Morbidity	Bronchopleural	- -	Stenosis	Local	Emeriano	ı
		(0))	(0_0)	fistula/dehiscence/ischemia	Broncnovascular fistula		recurrence	Empyema (%)	5-year Survival (%)
	1915	20.9	ı	10.1	2.9	ı	4.2	8.6	
	134	12.7	38.8	17.2b	ı	ı	ı	2.2	
	60	15.0	45.0	16.7b	ı	I	3.3	ı	42
2 5	231	16.0	35.5	21.6	ı	7.4	5.0	14.7	25
2 10	65	ĽL	50.8	10.8	ı	4.6	ı	T.T	27
	119	7.6	47.1	10.1	ı	2.5	4.2	5.0	44
	53	7.5	11.3	3.8	ı	I	I	1.9	33
	64	3.1	40.6	10.9	ı	I	I	10.9	31
	51	10.9	48.8	9.4	ı	I	I	31	42.2
	73	8.2	10	5	ı	I	S	ı	42.2
	1915	5.5	ı	3.0	2.5	4.8	12.5	2.0	40
	112	ı	ı	5.6	1.8	6.3	7.1	ı	
	72	4.0	11.0	1.4	ı	2.8	1.4	1.4	42
	110	2.7	44.5	3.6	6.0	3.6	ı	ı	39
Tronc et al., ^[25] 2000	184	1.6	15.8	1.1	ı	2.2	ı	2.2	52
Fadel et al., ^[26] 2002	169	2.4	12.4	1.2	1.2	1.2	3.8	2.4	52
Mezzetti et al., ^[27] 2002	83	3.6	10.8	3.6	ı	ı	20.0	·	43
Terzi et al., ^[28] 2002	160	11.3	24.4	8.1	1.9	5.6	I	·	39
Hollaus et al., ^[29] 2003	108	5.5	26.8	2.8	ı	ı	I	2.8	ı
Burfeind et al. ^[30] 2005	73	2.7	37.0	1.4	0.0	9.6	2.7	ı	
Lausberg et al., ^[31] 2005	171	1.8	ı	0.6	ı	0.0	ı	0.0	43-46
Ludwig et al., ^[32] 2005	116	4.3	ı	6.9	ı	0.9	ı	1.7	39
Takeda et al., ^[33] 2006	62	4.8	45.2	3.2	ı	ı	9.7	6.7	54
Yildizeli et al., ^[34] 2007	218	4.1	22.9	3.7	6.0	1.8	5.3	1.8	53
Rea et al., ^[35] 2008	199	4.5	17.9	1.0	2.0	15.1	ı	1.0	40
Yamamoto et al. ^[36] 2008	201	1.5	39.8	2.0	ı	1.5	2.5	3.0	58
Merritt et al., ^[37] 2009	196	2.0	34.6	2.0	0.0	0.0	4.8	2.0	44
Milman et al., ^[38] 2009	64	3.1	45.3	0.0	1.6	1.6	4.7		41-48
Gómez-Caro et al. ^[39] 2011	58	3.4	34.5	0.0	1.7	0.0	1.7	3.4	62
Storelli et al., ^[40] 2012	103	2.9	23.3	0.0	0.0	1.0	7.8	·	63
Gonzalez et al., ^[41] 2013	66	3.0	50.5	2.0	ı	3.0	I	·	28-45
Bylicki et al., ^[42] 2014	108			9.3	ı	12.0	I	·	ı
Comacchio et al., ^[43] 2019	159	0.006	29	0.02	I	0.09	ı		50

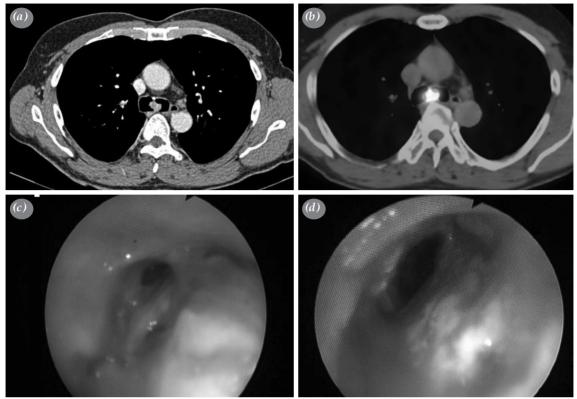

Figure 3. The patient who underwent carina resection due to a squamous cell lung carcinoma; (a and b) Image of tumor on thoracic computed tomography mediastinal window and 18F-fluorodeoxyglucose (18F-FDG) positron emission tomography/computed tomography image, (c) postoperative first-month bronchoscopy, stricture in the right main bronchus is seen. (d) After dilatation view of the right main bronchus.

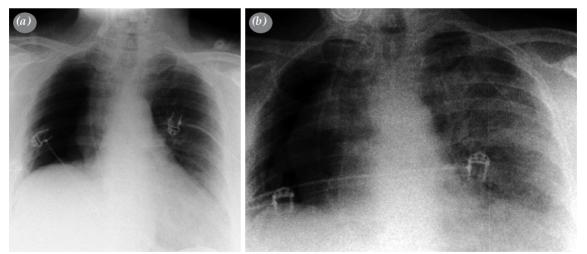

Figure 4. The patient who underwent right pneumonectomy due to a lung adenocarcinoma; (a) Chest radiograph taken in the early postoperative period and (b) on postoperative Day 3. Due to post-pneumonectomy pulmonary edema, the patient died on postoperative Day 3.

fistula may close spontaneously in the late period. However, if the fistula cannot be controlled with conservative treatment, surgical exploration should be considered. Debridement, closure with absorbable sutures, and pedicled omental or muscle flap buttress should be done. Late bronchial stenosis may develop after BPF, as well.^[4] Completion pneumonectomy becomes necessary, if the repair of the anastomosis is deemed impossible.

Bronchovascular fistula

Bronchovascular fistulas are catastrophic complications. These fistulas have been reported in 2.9% of patients undergoing carinal resections.^[12] They occur in 0 to 2.5% of patients after SR. Although BVFs are rare, they have a very poor prognosis invariably.^[22-43] Massive hemoptysis can be seen in these patients and they may die suddenly. This massive bleeding is often a successor of a sentinel bleed caused by an anastomotic breakdown and erosion into the adjacent pulmonary artery. Once confirmed, immediate surgical intervention is warranted for BVFs. Mortality is close to 100%, and only very few can be diagnosed early and applied emergent surgical correction. In this case, completion pneumonectomy should be considered. If the patient's pulmonary function capacity is not suitable for pneumonectomy, repair should be attempted.

The incidence of pulmonary embolism and acute thrombosis reported in the literature is 1.9% after bronchoplastic procedures and pulmonary artery reconstructions.^[44] A cardiac arrest with pulseless electrical activity following PA thrombosis can be induced by a rapid pressure overload and right ventricular dysfunction, thereby leading to a decrease in the left ventricular preload.[45] Thoracic computed tomography (CT) and transthoracic echocardiography are the most commonly used methods to demonstrate pulmonary artery thrombosis after surgery. The use of intraoperative anticoagulation is recommended for the prevention of postoperative pulmonary artery thrombosis in patients undergoing vascular SR.[46] Unlike past practices, the currently administered anticoagulation regimen is as follows: intravenous injection of 1,500 U sodium heparin during the resection without reversal by protamine sulfate at the end of the procedure and 6,000 U/day low-molecularweight heparin (LMWH) administered subcutaneously for seven days after surgery.^[47,48] If bleeding occurs due to heparin in the postoperative period, protamine sulfate should be used. Furthermore, since pulmonary artery thrombosis may develop in the late postoperative period, patients should be followed closely.^[49]

Post-pneumonectomy pulmonary edema

Post-pneumonectomy pulmonary edema is a catastrophic complication that can develop two to three days after surgery. It may present with clinically progressive dyspnea, tachypnea, hypoxia and hypercapnia. Radiological findings are consistent with interstitial pulmonary edema (Figure 4). Histological findings are similar to ARDS. There are many factors in the pathophysiology of post-pneumonectomy pulmonary edema, such as extensive lymph node dissection, pulmonary endothelial damage, increased pulmonary capillary pressure, fluid overload and right ventricular dysfunction. It has been reported in 4 to 14% of cases undergoing a carinal resection. The treatment protocol is similar to ARDS. Fluid restriction, morphine, diuretic, mechanical ventilator support and, in some cases, extracorporeal membrane oxygenation are used in the treatment.^[9,13,15,18]

Local tumor recurrence

Considering a local recurrence of tumor as a late complication of sleeve lobectomy, surveillance bronchoscopy is warranted in these patients biannually. An opportunity for re-resection may be offered by early detection in some cases. Radiation therapy can be utilized in poor surgical candidates for re-resection or completion pneumonectomy. Fewer than 5 to 10% of the cases of carinal and SRs have local recurrence^[12,26,27]

In conclusion, SR has been developed as an alternative to pneumonectomy in lung cancer patients with limited respiratory reserve for the preservation of the healthy pulmonary tissue distal to the tumor. In addition, due to its lower mortality and morbidity rates than pneumonectomy, it is also performed in patients with adequate respiratory reserve. To minimize postoperative complications following bronchoplastic procedures, patients should be selected meticulously and technical details should be considered carefully. Complications are often devastating and require early diagnosis and intensive treatment. Unsuccessful management of these complications often leads to death.

Data Sharing Statement: The data that support the findings of this study are available from the corresponding author upon reasonable request.

Author Contributions: Idea/concept, design, control/ supervision, analysis and/or interpretation, writing the article, critical review, other: Y.K., C.Y.; Data collection and/or processing, literature review, references and fundings, materials: Y.K.

Conflict of Interest: The authors declared no conflicts of interest with respect to the authorship and/or publication of this article.

Funding: The authors received no financial support for the research and/or authorship of this article.

REFERENCES

- Wright CD. Sleeve lobectomy in lung cancer. Semin Thorac Cardiovasc Surg 2006;18:92-5. doi: 10.1053/j. semtcvs.2006.05.003.
- Bölükbas S, Ghezel-Ahmadi D, Kudelin N, Biancosino C, Eberlein M, Schirren J. Sleeve resections for the treatment of non-small cell lung cancer. Minerva Chir 2011;66:329-39.
- Predina JD, Kunkala M, Aliperti LA, Singhal AK, Singhal S. Sleeve lobectomy: Current indications and future directions. Ann Thorac Cardiovasc Surg 2010;16:310-8.
- Mazzella A, Pardolesi A, Maisonneuve P, Petrella F, Galetta D, Gasparri R, et al. Bronchopleural fistula after pneumonectomy: Risk factors and management, focusing on open-window thoracostomy. Semin Thorac Cardiovasc Surg 2018;30:104-13. doi: 10.1053/j.semtcvs.2017.10.003.
- Bölükbas S, Baldes N, Bergmann T, Eberlein M, Beqiri S. Standard and extended sleeve resections of the tracheobronchial tree. J Thorac Dis 2020;12:6163-72. doi: 10.21037/jtd.2020.02.65.
- Cerfolio RJ, Bryant AS. Surgical techniques and results for partial or circumferential sleeve resection of the pulmonary artery for patients with non-small cell lung cancer. Ann Thorac Surg 2007;83:1971-7. doi: 10.1016/j.athoracsur.2007.01.048.
- Tapias LF, Ott HC, Mathisen DJ. Complications following carinal resections and sleeve resections. Thorac Surg Clin 2015;25:435-47. doi: 10.1016/j.thorsurg.2015.07.003.
- Caso R, Watson TJ, Khaitan PG, Marshall MB. Outcomes of minimally invasive sleeve resection. J Thorac Dis 2018;10:6653-9. doi: 10.21037/jtd.2018.10.97.
- Mitchell JD. Carinal resection and reconstruction. Chest Surg Clin N Am 2003;13:315-29. doi: 10.1016/s1052-3359(03)00035-8.
- Yavuzer S, Yüksel C, Kutlay H. Segmental bronchial sleeve resection: Preserving all lung parenchyma for benign/lowgrade neoplasms. Ann Thorac Surg 2010;89:1737-43. doi: 10.1016/j.athoracsur.2010.02.060.
- Sheski FD, Mathur PN. Long-term results of fiberoptic bronchoscopic balloon dilation in the management of benign tracheobronchial stenosis. Chest 1998;114:796-800. doi: 10.1378/chest.114.3.796.
- Tedder M, Anstadt MP, Tedder SD, Lowe JE. Current morbidity, mortality, and survival after bronchoplastic procedures for malignancy. Ann Thorac Surg 1992;54:387-91. doi: 10.1016/0003-4975(92)91413-4.
- Mitchell JD, Mathisen DJ, Wright CD, Wain JC, Donahue DM, Moncure AC, et al. Clinical experience with carinal resection. J Thorac Cardiovasc Surg 1999;117:39-53. doi: 10.1016/s0022-5223(99)70468-x.
- Mitchell JD, Mathisen DJ, Wright CD, Wain JC, Donahue DM, Allan JS, et al. Resection for bronchogenic carcinoma involving the carina: Long-term results and effect of nodal status on outcome. J Thorac Cardiovasc Surg 2001;121:465-71. doi: 10.1067/mtc.2001.112832.
- Porhanov VA, Poliakov IS, Selvaschuk AP, Grechishkin AI, Sitnik SD, Nikolaev IF, et al. Indications and results of sleeve carinal resection. Eur J Cardiothorac Surg 2002;22:685-94. doi: 10.1016/s1010-7940(02)00523-7.

- Regnard JF, Perrotin C, Giovannetti R, Schussler O, Petino A, Spaggiari L, et al. Resection for tumors with carinal involvement: Technical aspects, results, and prognostic factors. Ann Thorac Surg 2005;80:1841-6. doi: 10.1016/j. athoracsur.2005.04.032.
- 17. de Perrot M, Fadel E, Mercier O, Mussot S, Chapelier A, Dartevelle P. Long-term results after carinal resection for carcinoma: Does the benefit warrant the risk? J Thorac Cardiovasc Surg 2006;131:81-9. doi: 10.1016/j. jtcvs.2005.07.062.
- Roviaro G, Vergani C, Maciocco M, Varoli F, Francese M, Despini L. Tracheal sleeve pneumonectomy: Longterm outcome. Lung Cancer 2006;52:105-10. doi: 10.1016/j. lungcan.2005.12.001.
- Eichhorn F, Storz K, Hoffmann H, Muley T, Dienemann H. Sleeve pneumonectomy for central non-small cell lung cancer: Indications, complications, and survival. Ann Thorac Surg 2013;96:253-8. doi: 10.1016/j.athoracsur.2013.03.065.
- Sezen CB, Kocaturk CI, Bilen S, Kalafat CE, Cansever L, Dincer SI, et al. Long-term outcomes of carinal sleeve resection in non-small cell lung cancer. Thorac Cardiovasc Surg 2020;68:190-8. doi: 10.1055/s-0039-1679959.
- Blatter J, Krueger T, Ris HB, Baeriswyl M, Lovis A, Zellweger M, et al. Complex tracheocarinal reconstructions using extrathoracic muscle flaps as airway substitutes. Ann Thorac Surg 2018;105:1492-8. doi: 10.1016/j.athoracsur.2018.01.021.
- 22. Kawahara K, Akamine S, Takahashi T, Nakamura A, Muraoka M, Tsuji H, et al. Management of anastomotic complications after sleeve lobectomy for lung cancer. Ann Thorac Surg 1994;57:1529-33. doi: 10.1016/0003-4975(94)90115-5.
- Gaissert HA, Mathisen DJ, Moncure AC, Hilgenberg AD, Grillo HC, Wain JC. Survival and function after sleeve lobectomy for lung cancer. J Thorac Cardiovasc Surg 1996;111:948-53. doi: 10.1016/s0022-5223(96)70369-0.
- 24. Icard P, Regnard JF, Guibert L, Magdeleinat P, Jauffret B, Levasseur P. Survival and prognostic factors in patients undergoing parenchymal saving bronchoplastic operation for primary lung cancer: A series of 110 consecutive cases. Eur J Cardiothorac Surg 1999;15:426-32. doi: 10.1016/s1010-7940(99)00048-2.
- Tronc F, Grégoire J, Rouleau J, Deslauriers J. Long-term results of sleeve lobectomy for lung cancer. Eur J Cardiothorac Surg 2000;17:550-6. doi: 10.1016/s1010-7940(00)00405-x.
- 26. Fadel E, Yildizeli B, Chapelier AR, Dicenta I, Mussot S, Dartevelle PG. Sleeve lobectomy for bronchogenic cancers: Factors affecting survival. Ann Thorac Surg 2002;74:851-9. doi: 10.1016/s0003-4975(02)03792-x.
- Mezzetti M, Panigalli T, Giuliani L, Raveglia F, Lo Giudice F, Meda S. Personal experience in lung cancer sleeve lobectomy and sleeve pneumonectomy. Ann Thorac Surg 2002;73:1736-9. doi: 10.1016/s0003-4975(02)03524-5.
- 28. Terzi A, Lonardoni A, Falezza G, Furlan G, Scanagatta P, Pasini F, et al. Sleeve lobectomy for non-small cell lung cancer and carcinoids: Results in 160 cases. Eur J Cardiothorac Surg 2002;21:888-93. doi: 10.1016/s1010-7940(02)00085-4.
- 29. Hollaus PH, Wilfing G, Wurnig PN, Pridun NS. Risk factors for the development of postoperative complications after

bronchial sleeve resection for malignancy: A univariate and multivariate analysis. Ann Thorac Surg 2003;75:966-72. doi: 10.1016/s0003-4975(02)04542-3.

- Burfeind WR Jr, D'Amico TA, Toloza EM, Wolfe WG, Harpole DH. Low morbidity and mortality for bronchoplastic procedures with and without induction therapy. Ann Thorac Surg 2005;80:418-22. doi: 10.1016/j.athoracsur.2005.02.058.
- Lausberg HF, Graeter TP, Tscholl D, Wendler O, Schäfers HJ. Bronchovascular versus bronchial sleeve resection for central lung tumors. Ann Thorac Surg 2005;79:1147-52. doi: 10.1016/j.athoracsur.2004.09.009.
- 32. Ludwig C, Stoelben E, Olschewski M, Hasse J. Comparison of morbidity, 30-day mortality, and long-term survival after pneumonectomy and sleeve lobectomy for non-small cell lung carcinoma. Ann Thorac Surg 2005;79:968-73. doi: 10.1016/j.athoracsur.2004.08.062.
- 33. Takeda S, Maeda H, Koma M, Matsubara Y, Sawabata N, Inoue M, et al. Comparison of surgical results after pneumonectomy and sleeve lobectomy for non-small cell lung cancer: Trends over time and 20-year institutional experience. Eur J Cardiothorac Surg 2006;29:276-80. doi: 10.1016/j.ejcts.2005.12.017.
- 34. Yildizeli B, Fadel E, Mussot S, Fabre D, Chataigner O, Dartevelle PG. Morbidity, mortality, and long-term survival after sleeve lobectomy for non-small cell lung cancer. Eur J Cardiothorac Surg 2007;31:95-102. doi: 10.1016/j. ejcts.2006.10.031.
- 35. Rea F, Marulli G, Schiavon M, Zuin A, Hamad AM, Rizzardi G, et al. A quarter of a century experience with sleeve lobectomy for non-small cell lung cancer. Eur J Cardiothorac Surg 2008;34:488-92. doi: 10.1016/j.ejcts.2008.05.027.
- 36. Yamamoto K, Miyamoto Y, Ohsumi A, Kojima F, Imanishi N, Matsuoka K, et al. Sleeve lung resection for lung cancer: Analysis according to the type of procedure. J Thorac Cardiovasc Surg 2008;136:1349-56. doi: 10.1016/j. jtcvs.2008.05.018.
- 37. Merritt RE, Mathisen DJ, Wain JC, Gaissert HA, Donahue D, Lanuti M, et al. Long-term results of sleeve lobectomy in the management of non-small cell lung carcinoma and low-grade neoplasms. Ann Thorac Surg 2009;88:1574-82. doi: 10.1016/j.athoracsur.2009.07.060.
- 38. Milman S, Kim AW, Warren WH, Liptay MJ, Miller C, Basu S, et al. The incidence of perioperative anastomotic complications after sleeve lobectomy is not increased after neoadjuvant chemoradiotherapy. Ann Thorac Surg 2009;88:945-51. doi: 10.1016/j.athoracsur.2009.05.084.
- 39. Gómez-Caro A, García S, Jiménez MJ, Matute P, Gimferrer JM, Molins L. Lung sparing surgery by means of extended broncho-angioplastic (sleeve) lobectomies.

Arch Bronconeumol 2011;47:66-72. doi: 10.1016/j. arbres.2010.09.010.

- 40. Storelli E, Tutic M, Kestenholz P, Schneiter D, Opitz I, Hillinger S, et al. Sleeve resections with unprotected bronchial anastomoses are safe even after neoadjuvant therapy. Eur J Cardiothorac Surg 2012;42:77-81. doi: 10.1093/ ejcts/ezr291.
- Gonzalez M, Litzistorf Y, Krueger T, Popeskou SG, Matzinger O, Ris HB, et al. Impact of induction therapy on airway complications after sleeve lobectomy for lung cancer. Ann Thorac Surg 2013;96:247-52. doi: 10.1016/j. athoracsur.2013.04.009.
- 42. Bylicki O, Vandemoortele T, Orsini B, Laroumagne S, D'Journo XB, Astoul P, et al. Incidence and management of anastomotic complications after bronchial resection: A retrospective study. Ann Thorac Surg 2014;98:1961-7. doi: 10.1016/j.athoracsur.2014.07.021.
- Comacchio GM, Schiavon M, Azzolina D, Mammana M, Marulli G, Zuin A, et al. Does induction therapy increase anastomotic complications in bronchial sleeve resections? World J Surg 2019;43:1385-92. doi: 10.1007/s00268-019-04908-0.
- 44. Rendina E, Venuta F. Reconstruction of the pulmonary artery. In: Pearson FG, Cooper JD, Deslauriers J, Ginsberg RJ, Hiebert CA, Patterson GA, et al. editors. Thoracic Surgery. Philadelphia: Churchill Livingstone; 1995. p. 1013-27.
- 45. Kürkciyan I, Meron G, Sterz F, Janata K, Domanovits H, Holzer M, et al. Pulmonary embolism as a cause of cardiac arrest: Presentation and outcome. Arch Intern Med 2000;160:1529-35. doi: 10.1001/archinte.160.10.1529.
- 46. Shrager JB, Lambright ES, McGrath CM, Wahl PM, Deeb ME, Friedberg JS, et al. Lobectomy with tangential pulmonary artery resection without regard to pulmonary function. Ann Thorac Surg 2000;70:234-9. doi: 10.1016/ s0003-4975(00)01492-2.
- 47. Rendina EA, Venuta F, De Giacomo T, Ciccone AM, Moretti M, Ruvolo G, et al. Sleeve resection and prosthetic reconstruction of the pulmonary artery for lung cancer. Ann Thorac Surg 1999;68:995-1002. doi: 10.1016/s0003-4975(99)00738-9.
- D'Andrilli A, Venuta F, Maurizi G, Rendina EA. Bronchial and arterial sleeve resection after induction therapy for lung cancer. Thorac Surg Clin 2014;24:411-21. doi: 10.1016/j. thorsurg.2014.07.006.
- 49. Kim SY, Seo JB, Chae EJ, Do KH, Lee JS, Song JW, et al. Filling defect in a pulmonary arterial stump on CT after pneumonectomy: Radiologic and clinical significance. AJR Am J Roentgenol 2005;185:985-8. doi: 10.2214/AJR.04.1515.