# Anomalous left coronary artery arising from the pulmonary artery repair with pulmonary artery reconstruction

Pulmoner arter çıkışlı sol koroner arterin pulmoner arter rekonstrüksiyonu ile düzeltilmesi

# M. Fatih Ayık,<sup>1</sup> Emrah Oğuz,<sup>1</sup> Pelin Öztürk,<sup>1</sup> Yüksel Atay,<sup>1</sup> Naim Ceylan,<sup>2</sup> Ertürk Levent,<sup>3</sup> Ruhi Özyürek,<sup>3</sup> Emin Alp Alayunt<sup>1</sup>

<sup>1</sup>Department of Cardiovascular Surgery, Medical Faculty of Ege University, İzmir, Turkey; <sup>2</sup>Department of Radiology, Medical Faculty of Ege University, İzmir, Turkey; <sup>3</sup>Department of Pediatric Cardiology, Medical Faculty of Ege University, İzmir, Turkey

**Background:** This study aims to report the clinical features, surgical management and outcome of patients with anomalous origin of the left coronary artery from the pulmonary artery (ALCAPA) who underwent Takeuchi operation combined with pulmonary artery reconstruction.

*Methods:* We retrospectively reviewed the charts of seven patients (2 females, 5 males, mean age  $53.3\pm52.1$  months; range 6 to 151 months) with the diagnosis of ALCAPA who underwent Takeuchi operation combined with pulmonary artery reconstruction between January 2007 and June 2010 in our clinic. Detailed cardiovascular examination including electrocardiography, chest X-ray, echocardiography, computed tomography coronary angiography and cardiac catheterization were performed preoperatively on all subjects. Demographic characteristics as well as pre- peri- and postoperative data were documented and evaluated.

**Results:** The most common symptom was periodic dyspnea (57.1%), however 28.6% of the patients were asymptomatic. The mean cardiopulmonary bypass duration and mean aortic cross-clamp time were  $105.8\pm33.0$  and  $69.4\pm35.1$  min, respectively. Postoperative durations of mechanical ventilation, Intensive Care Unit stay, and normal ward stay were  $15.0\pm14.9$  hours,  $1.8\pm0.5$  days, and  $6.0\pm2.7$  days, respectively. Malignant arrhythmia was the only complication of surgery which was identified in one patient who died at the 36 hour of post cardiac surgery. Six of seven patients who underwent Takeuchi operation with pulmonary artery reconstruction (85.7%) survived and among all of the surviving patients were symptom-free within a mean follow-up of  $11.7\pm10.3$  months.

*Conclusion:* ALCAPA is a kind of pathology which can be corrected by surgery and an early diagnosis and intervention are of utmost importance for the long-term prognosis.

Key words: ALCAPA; pulmonary artery reconstruction; Takeuchi operation.

*Amaç:* Bu çalışmada kliniğimizde pulmoner arter çıkışlı sol koroner arter anomalisi (ALCAPA) tanısı konmuş olan hastaların klinik özellikleri, cerrahi tedavisi ve Takeuchi ameliyatı ile birlikte pulmoner arter rekonstrüksiyonu sonuçları bildirildi.

*Çalışma planı:* Ocak 2007 - Haziran 2010 tarihleri arasında kliniğimizde Takeuchi ameliyatı ile birlikte pulmoner arter rekonstrüksiyonu yapılan yedi hastanın (2 kız, 5 erkek; ort. yaş 53.3±52.1 ay; dağılım 6-151 ay) kayıtları retrospektif olarak değerlendirildi. Tüm hastalara ameliyat öncesi detaylı kardiyovasküler muayene, elektrokardiyografi, direkt göğüs filmi, ekokardiyografi, bilgisayarlı tomografi koroner anjiyografi ve kardiyak kateterizasyon yapıldı. Demografik özellikler, ameliyat öncesi, esnası ve sonrası veriler kaydedilerek değerlendirildi.

**Bulgular:** En sık görülen semptom, periyodik dispne (%57.1) idi, ancak hastaların %28.6'sı asemptomatik idi. Ortalama kardiyopulmoner baypas süresi ve ortalama aort kros-klemp süresi, sırasıyla 105.8 $\pm$ 33.0 ve 69.4 $\pm$ 35.1 daki-ka idi. Ameliyat sonrası mekanik solunum süresi ortalama 15.0 $\pm$ 14.9 saat, yoğun bakımda kalış süresi 1.8 $\pm$ 0.5 gün ve hastanede kalış süresi 6.0 $\pm$ 2.7 gün olarak bulundu. Ameliyatın tek komplikasyonu olan malign aritmilere bağlı olarak 36. saatte bir hasta kaybedildi. Takeuchi ameliyatı ile birlikte pulmoner arter rekonstrüksiyonu yapıyan yedi hastanın altısı (%85.7) ortalama 11.7 $\pm$ 10.3 ay takip süresince semptomsuz izlendi.

**Sonuç:** ALCAPA cerrahi olarak düzeltilebilir bir patoloji olup, erken tanı ve tedavi uzun dönem prognoz açısından önemlidir.

Anahtar sözcükler: ALCAPA; pulmoner arter rekonstrüksiyonu; Takeuchi ameliyatı.



Available online at www.tgkdc.dergisi.org doi: 10.5606/tgkdc.dergisi.2012.147 QR (Quick Response) Code Received: August 11, 2011 Accepted: February 16, 2012 Correspondence: M. Fatih Ayık, M.D. Ege Üniversitesi Tıp Fakültesi Kalp ve Damar Cerrahisi Anabilim Dalı, 35100 Bornova, İzmir, Turkey. Tel: +90 232 - 390 40 61 e-mail: fayik35@yahoo.com Coronary artery anomalies occur in approximately 1% of the general population,<sup>[1]</sup> and most of the cases are incidentally diagnosed during coronary angiography. Symptoms such as arrhythmias, syncope, chest pain, myocardial infarction, and sudden cardiac death are predominantly related to myocardial ischemia and dilated cardiomyopathy. Cardiomyopathies associated with coronary artery anomalies can be successfully treated via surgical interventions; hence, it is very important to diagnose the disease as early as possible. Anomalous left coronary artery from the pulmonary artery (ALCAPA) is a rare congenital coronary artery anomaly with an incidence rate of approximately 0.2-0.5% of all congenital heart disease. It usually occurs in isolation but can be associated with other congenital cardiac malformations. Bland, White, and Garland described this anomaly in 1933, and that is why ALCAPA bears the eponym Bland-White-Garland syndrome.[2-4]

Anomalous left coronary artery from the pulmonary artery presents in infancy with varying symptoms of myocardial ischemia, left ventricular dysfunction, mitral regurgitation, cardiomyopathy, and progressive heart failure. Approximately 15% of patients can survive past childhood depending on the development of collateral circulation; however, sudden cardiac death may be seen as the first clinical presentation.[4-6] Urgent surgical intervention is mandatory after the confirmation of diagnosis, and the Takeuchi operation is most often preferred.<sup>[7,8]</sup> This operation involves the creation of an aortopulmonary window and an intrapulmonary tunnel extending from the anomalous ostium to the window. In this retrospective study, we examined patients with a confirmed diagnosis of ALCAPA who underwent the Takeuchi operation combined with pulmonary artery reconstruction in the Cardiovascular Surgery department of our clinic with the goal of reporting the clinical features, surgical management, and outcomes of these patients.

# PATIENTS AND METHODS

We retrospectively reviewed the charts of seven patients (2 females, 5 males; mean age  $42.3\pm56.8$  months; range 6 to 151 months) who had been diagnosed with ALCAPA and had been referred to our clinic between January 2007 and June 2010. None of them had undergone any previous surgical procedure. All of the patients had a detailed preoperative cardiovascular examination that included electrocardiography, a chest roentgenogram, echocardiography (ECG), computed tomographic (CT) coronary angiography, and cardiac catheterization. Axial CT was performed by using a 128-section multi-detector CT scanner

(Somatom Definition AS-plus, Siemens, Erlangen, Germany) with the following scanning parameters: 250 mAs, 120 kV, pitch 0.2, and 0.6 mm section thickness. The scanning direction was craniocaudal, and it extended from the arcus aorta to the diaphragm during a single breath hold (Figure 1). Iodinated contrast material was injected through a catheter in the antecubital vein at a rate of 5.5 mL/sec with an automatic injector.

All of the seven patients underwent the Takeuchi operation combined with pulmonary artery reconstruction in our clinic,, and informed consent was obtained from the parents of the patients before surgery. In this procedure, a cardiopulmonary bypass (CPB) was established by aorto-bicaval cannulation. After the replacement of both the aortic root vent and the right superior pulmonary vein vent, blood cardioplegia was initiated. Under CPB, a pulmonary arteriotomy was performed, and the ostium of the left main coronary artery was observed. Then an aortopulmonary window was made, and an intrapulmonary tunnel extending from the anomalous ostium to the window was created via pericardial patch (Figures 2 and 3). At the end of the anastomosis, the pulmonary artery was enlarged using a Dacron patch. Stenosis of the left main coronary artery ostium was present in one patient (patient number 1); hence, coronary artery bypass grafting (CABG) was combined along with the surgical intervention. Ligation of patent ductus arteriosus (PDA) was performed during the surgery in another patient (patient number 4). Detailed postoperative cardiovascular examinations comprised

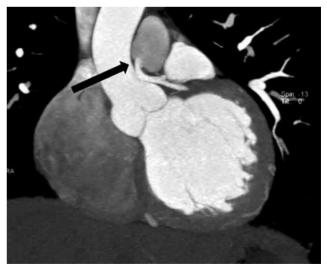

**Figure 1.** Preoperative coronal maximum intensity projection showing the computed tomography angiography image which revealed the left main coronary artery originating from the pulmonary artery (arrow).

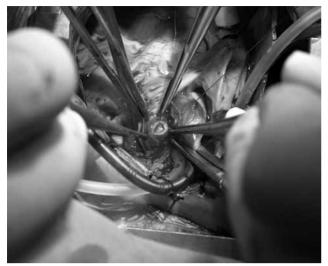

Figure 2. Creation of the aortopulmonary window.

of electrocardiography, a chest roentgenogram, ECG, and CT coronary angiography (Figure 4) were then performed and recorded for statistical analysis at postoperative six-month intervals by pediatric cardiologists.

The data was stored on a computed database and analyzed using the Statistical Package for the Social Sciences 15.0 version software program for Windows (SPSS Inc., Chicago, Illinois, USA). Wilcoxon signed rank tests were used in the statistical analysis, and a p value less than 0.05 was considered to be significant.

## RESULTS

Symptoms at referral were periodic dyspnea in four patients (57.1%) and cardiac arrest in another (14.3%). However, two of these (28.6%) were asymptomatic. Concomitant systemic pathologies were thrombocytosis in one patient (14.3%), hydronephrosis in one (14.3%) and sepsis in another (14.3%). Five patients had ALCAPA that occurred in isolation (71.4%). One of these (14.3%) had PDA and one (14.3%) had pulmonary hypertension. Due to the lack of specificity in the clinical manifestations, five patients in our study population (71.4%) had a false initial diagnosis. The diagnoses at referral were dilated cardiomyopathy in three patients (42.9%), atrial septal defect in one (14.3%), and coronary arteriovenous fistula with mitral valve prolapse in another (14.3%). On preoperative ECG, the mean left ventricular ejection fraction (LVEF) and the left ventricular end-diastolic diameter (LVEDD) were measured as 47.3±11.3% and 36.4±6.0 mm, respectively. The preoperative mean pulmonary artery diameter (PAD) was measured as 15.7±1.0 mm

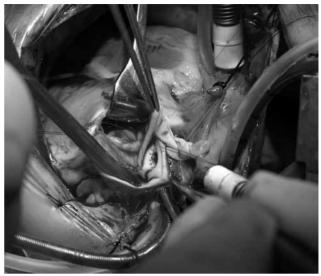

**Figure 3.** Creation of the intrapulmonary tunnel extending from the anomalous ostium to the window via pericardial patch.

by axial CT scans. The demographics of all patients are shown in Table 1.

All of the seven patients underwent the Takeuchi operation combined with pulmonary artery reconstruction. The mean CPB duration and mean aortic cross-clamp time were  $95.9\pm31.2$  and  $65.0\pm29.8$  minutes, respectively. Only one patient (14.3%), who had been diagnosed with sepsis preoperatively (patient number 5), required inotropic support. Postoperative nitrate was ordered in all patients. Postoperative durations of mechanical ventilation (hours), intensive care unit

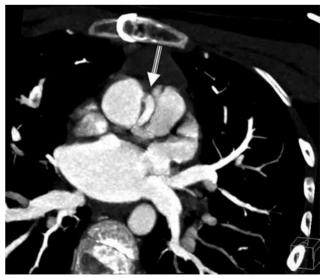

**Figure 4.** Axial maximum intensity projection coronary computed tomographic angiography image shows the anastomotic site between left mean coronary artery and aorta with pulmonary tunnel after Takeuchi operation (arrow).

Age (months)	C	~ .					
gender	Concomitant cardiac pathology	Concomitant systemic pathology	Preoperative LVEF (%)	Preoperative LVEDD (mm)	PAD (mm)	CPB time (minutes)	Cross-clamp time (minutes)
92/M	No	No	66	43	16	152	130
151/M	PHT	Hydronephrosis	55	46	17	60	39
12/M	No	No	44	36	16	92	64
6/F	PDA	Thrombocytosis	48	34	14	111	61
9/F	No	Sepsis	30	29	16	109	56
15/M	No	Ňo	47	35	16	75	55
11/M	No	No	41	32	15	72	50
	gender 92/M 151/M 12/M 6/F 9/F 15/M	gendercardiac pathology92/MNo151/MPHT12/MNo6/FPDA9/FNo15/MNo	gendercardiac pathologysystemic pathology92/MNoNo151/MPHTHydronephrosis12/MNoNo6/FPDAThrombocytosis9/FNoSepsis15/MNoNo	gendercardiac pathologysystemic pathologyLVEF (%)92/MNoNo66151/MPHTHydronephrosis5512/MNoNo446/FPDAThrombocytosis489/FNoSepsis3015/MNoNo47	gendercardiac pathologysystemic pathologyLVEF (%)LVEDD (mm)92/MNoNo6643151/MPHTHydronephrosis554612/MNoNo44366/FPDAThrombocytosis48349/FNoSepsis302915/MNoNo4735	gendercardiac pathologysystemic pathologyLVEF (%)LVEDD (mm)(mm)92/MNoNo664316151/MPHTHydronephrosis55461712/MNoNo4436166/FPDAThrombocytosis4834149/FNoSepsis30291615/MNoNo473516	gender cardiac pathology systemic pathology LVEF (%) LVEDD (mm) (mm) (minutes)   92/M No No 66 43 16 152   151/M PHT Hydronephrosis 55 46 17 60   12/M No No 44 36 16 92   6/F PDA Thrombocytosis 48 34 14 111   9/F No Sepsis 30 29 16 109   15/M No No No 47 35 16 75

Table 1. Demographics of the patients

LVEF: Left ventricular ejection fraction; LVEDD: Left ventricular end-diastolic diameter; PAD: Pulmonary artery diameter; CPB: Cardiopulmonary bypass; Cross-clamp; Aortic cross-clamp; PHT: Pulmonary hypertension; PDA: Patent ductus arteriosus.

(ICU) stay (days), and normal ward stay (days) were  $11.6\pm11.4$ ,  $1.4\pm0.5$ , and  $5.3\pm0.8$ , respectively. Malignant arrhythmia related to hyperkalemia secondary to severe metabolic acidosis was the only complication that was identified in one patient (patient number 5) who died at the postoperative  $36^{th}$  hour. Sepsis and metabolic acidosis were preoperatively present in this patient owing to a prolonged pediatric ICU stay due to cardiac failure and pneumonia.

On ECG performed at the last follow-up, the mean LVEF and LVEDD were measured as  $67.3\pm4.5\%$  and  $33.7\pm4.8$  mm, respectively. The postoperative mean PAD was measured as  $16.0\pm1.3$  mm via axial CT scan. Six of the seven patients who underwent the Takeuchi operation combined with pulmonary artery reconstruction (85.7%) are still alive, and among these surviving patients, 100% have improved or are currently symptom-free (mean follow-up period  $15.3\pm9.2$  months). Both the improvement in LVEF and the decrease in LVEDD of the surviving patients were statistically significant (p=0.027 and p=0.027, respectively), but no statistical significance was found between preand postoperative PADs (p=0.157). The postoperative patient data is documented in Table 2.

DISCUSSION						
	1	1	c.			

Anomalous left coronary artery from the pulmonary artery is a rather rare congenital anomaly with an incidence of only 0.2-0.5% of all congenital heart disease and occurs approximately once per 300.000 live births. The embryological etiology is speculated to be abnormal septation of the conotruncus into the aorta and pulmonary artery or persistence of the pulmonary endothelial buds together with involution of the aortic buds that eventually form the coronary arteries. It usually occurs in isolation but can be associated with other congenital cardiac malformations such as patent ductus arteriosus (PDA), ventricular septal defect, tetralogy of Fallot, and coarctation of the aorta<sup>[1-4]</sup>

The equivalence of the pulmonary artery pressure and the left ventricular end-diastolic pressure secondary to PDA is the main factor for the lack of ALCAPA symptoms in prenatals. After birth, both the pressure and the resistance of the pulmonary artery start to decrease, and perfusion of the left ventricular myocardium fails. This leads to myocardial ischemia and triggers formation of collateral circulation between the two coronary artery systems. Because of the low pulmonary vascular

Patient	Inotropic support	Nitrate	Mechanical ventilation (hours)	ICU stay (days)	Ward stay (days)	Complication	LVEF (%)	LVEDD (mm)	PAD (mm)	Currently surviving	Follow-up (months)
			(nours)	•••	(uays)						
1	No	Yes	6	2	6	-	72	36	16	Yes	15
2	No	Yes	3	1	6	-	60	42	17	Yes	12
3	No	Yes	8	1	6	-	64	32	16	Yes	30
4	No	Yes	15	2	5	_	68	29	14	Yes	6
5	Yes	Yes	36	2	-	Arrythmia*	-	-	-	No	_
6	No	Yes	6	1	4	_	71	33	16	Yes	7
7	No	Yes	7	1	5	_	69	30	15	Yes	22

ICU: Intensive care unit; LVEF: Left ventricular ejection fraction; LVEDD: Left ventricular end-diastolic diameter; PAD: Pulmonary artery diameter; \* Malignant arrythmia related to hyperkalemia secondary to severe metabolic acidosis.

#### Table 2. Postoperative patient data

resistance, the left coronary artery flow misdirects into the pulmonary trunk, which is known as the coronary steal phenomenon. As a result of the perfusion deficit in the left ventricular myocardium, left ventricular dysfunction, mitral valve insufficiency, cardiomyopathy, and congestive heart failure symptoms may emerge in the young infant.<sup>[9]</sup> Within the first two months of life, approximately 85% of patients present with clinical symptoms of congestive heart failure, for example tachypnea, tachycardia, diaphoresis after feeding, and poor weight gain.<sup>[4,5,9,10]</sup> Electrocardiography, chest roentgenogram, ECG, and CT coronary angiography help make the differential diagnosis; however, cardiac catheterization is the gold standard for this anomaly.

Due to the nonspecific symptoms of ALCAPA, 71.4% of the patients had a false initial diagnosis in our study, and this rate was consistent with the literature.<sup>[3,11]</sup> However, Zheng et al.<sup>[12]</sup> established a correct diagnosis by ECG in most of their cases and also suggested angiography as a posssible gold standard for confirming the diagnosis. Screening the left-to-right shunting blood flow and measuring the pulmonary artery pressure via right heart catheterization can also successfully help to establish the correct diagnosis.

The treatment of choice for ALCAPA is urgent surgical intervention that mainly targets the correction of the coronary steal phenomenon. Although favorable prognosis was reported in several case reports, ligation of the left coronary artery (LCA) at its origin from the pulmonary artery or transcatheter occlusion of LCA are abandoned after high mortality rates were reported by most of the studies.<sup>[2,13-16]</sup> Transcatheter occlusion might be an alternative treatment of choice for ALCAPA patients who were planning to undergo LCA ligation surgery.<sup>[17]</sup> The most popular surgical methods create two coronary artery systems via LCA ligation plus CABG, the Takeuchi operation, or LCA reimplantation.<sup>[3,4,7,11,18-21]</sup> We preferred to perform the Takeuchi operation combined with pulmonary artery reconstruction in our study population. While the major complications of the Takeuchi operation are occlusion of the intrapulmonary tunnel and supravalvular pulmonary stenosis, such postoperative complications were not seen in our patients owing to the dilatation of the pulmonary artery using a Dacron patch.[14,22-24] The literature documents excellent prognoses after early surgical interventions in cases who did not develop postoperative ventricular tachyarrhythmia or cardiac arrest related with left ventricular dysfunction.[3,7,25-27] Although the results of surgical treatment for ALCAPA are favorable, an early diagnosis and urgent surgical intervention are crucial for long-term prognosis.

In conclusion, enlargement of the pulmonary artery in order to avoid postoperative complications of the Takeuchi procedure, such as supravalvular pulmonary artery stenosis and occlusion of the intrapulmonary tunnel, was found to be safe and effective in patients with ALCAPA. However, similar trials are needed to conclusively identify the best surgical procedure for this group of patients.

#### **Declaration of conflicting interests**

The authors declared no conflicts of interest with respect to the authorship and/or publication of this article.

#### Funding

The authors received no financial support for the research and/or authorship of this article.

### REFERENCES

- Sundaram B, Kreml R, Patel S. Imaging of coronary artery anomalies. Radiol Clin North Am 2010;48:711-27.
- Kreutzer C, Schlichter AJ, Roman MI, Kreutzer GO. Emergency ligation of anomalous left coronary artery arising from the pulmonary artery. Ann Thorac Surg 2000;69:1591-2.
- Zheng JY, Han L, Ding WH, Jin M, Zhang GZ, Xiao YY, et al. Clinical features and long-term prognosis of patients with anomalous origin of the left coronary artery from the pulmonary artery. Chin Med J (Engl) 2010;123:2888-94.
- Dodge-Khatami A, Mavroudis C, Backer CL. Anomalous origin of the left coronary artery from the pulmonary artery: collective review of surgical therapy. Ann Thorac Surg 2002;74:946-55.
- Singh TP, Di Carli MF, Sullivan NM, Leonen MF, Morrow WR. Myocardial flow reserve in long-term survivors of repair of anomalous left coronary artery from pulmonary artery. J Am Coll Cardiol 1998;31:437-43.
- Malik V, Pandey A, Chauhan S, Airan B. Use of extracorporeal membrane oxygenator support to salvage an infant with anomalous left coronary artery from pulmonary artery. Ann Card Anaesth 2011;14:51-4.
- Ben Ali W, Metton O, Roubertie F, Pouard P, Sidi D, Raisky O, et al. Anomalous origin of the left coronary artery from the pulmonary artery: late results with special attention to the mitral valve. Eur J Cardiothorac Surg 2009;36:244-8.
- Kats Y, Solanki P, Waller AH, Maldjian PD, Hamirani K, Tsai SC, et al. An unusual combination of an anomalous origin of the left coronary artery from the pulmonary artery (ALCAPA) and a right coronary artery system with two separate ostia from the aorta in an adult. Echocardiography 2010;27:E13-7.
- Schwerzmann M, Salehian O, Elliot T, Merchant N, Siu SC, Webb GD. Images in cardiovascular medicine. Anomalous origin of the left coronary artery from the main pulmonary artery in adults: coronary collateralization at its best. Circulation 2004;110:e511-3.
- Brown JW, Ruzmetov M, Parent JJ, Rodefeld MD, Turrentine MW. Does the degree of preoperative mitral regurgitation

predict survival or the need for mitral valve repair or replacement in patients with anomalous origin of the left coronary artery from the pulmonary artery? J Thorac Cardiovasc Surg 2008;136:743-8.

- Zheng J, Ding W, Xiao Y, Jin M, Zhang G, Cheng P, et al. Anomalous origin of the left coronary artery from the pulmonary artery in children: 15 years experience. Pediatr Cardiol 2011;32:24-31.
- Glaser J, Rosenman D, Balkin J, Zion MM, Yakirevich V, Vidne B. Anomalous origin of the left coronary artery from the pulmonary artery: new electrocardiographic, echocardiographic and surgical observations. J Cardiovasc Surg (Torino) 1986;27:347-50.
- Carrel T, Pasic M, Turina MI. Ventricular aneurysmectomy and coronary artery ligation: an alternative method of treatment of ALCAPA syndrome. Ann Thorac Surg 1993;55:1594-5.
- Wollenek G, Domanig E, Salzer-Muhar U, Havel M, Wimmer M, Wolner E. Anomalous origin of the left coronary artery: a review of surgical management in 13 patients. J Cardiovasc Surg (Torino) 1993;34:399-405.
- 15. Bunton R, Jonas RA, Lang P, Rein AJ, Castaneda AR. Anomalous origin of left coronary artery from pulmonary artery. Ligation versus establishment of a two coronary artery system. J Thorac Cardiovasc Surg 1987;93:103-8.
- Kececioglu D, Voth E, Morguet A, Munz DL, Vogt J. Myocardial ischemia and left-ventricular function after ligation of left coronary artery (Bland-White-Garland syndrome): a long-term follow-up. Thorac Cardiovasc Surg 1992;40:283-7.
- Collins N, Colman J, Benson L, Hansen M, Merchant N, Horlick E. Successful percutaneous treatment of anomalous left coronary artery from pulmonary artery. Int J Cardiol 2007;122:e29-31.
- Wu QY, Xu ZH. Surgical treatment of anomalous origin of coronary artery from the pulmonary artery. Chin Med J (Engl) 2008;121:721-4.

- Peña E, Nguyen ET, Merchant N, Dennie G. ALCAPA syndrome: not just a pediatric disease. Radiographics 2009;29:553-65.
- 20. Lange R, Vogt M, Hörer J, Cleuziou J, Menzel A, Holper K, et al. Long-term results of repair of anomalous origin of the left coronary artery from the pulmonary artery. Ann Thorac Surg 2007;83:1463-71.
- 21. Fehrenbacher TA, Mitchell ME, Ghanayem NS, Tweddell JS. Surgery and critical care for anomalous coronary artery from the pulmonary artery. Cardiol Young 2010;20 Suppl 3:35-43.
- Schwartz ML, Jonas RA, Colan SD. Anomalous origin of left coronary artery from pulmonary artery: recovery of left ventricular function after dual coronary repair. J Am Coll Cardiol 1997;30:547-53.
- Backer CL, Stout MJ, Zales VR, Muster AJ, Weigel TJ, Idriss FS, et al. Anomalous origin of the left coronary artery. A twenty-year review of surgical management. J Thorac Cardiovasc Surg 1992;103:1049-57.
- 24. Birk E, Stamler A, Katz J, Berant M, Dagan O, Matitiau A, et al. Anomalous origin of the left coronary artery from the pulmonary artery: diagnosis and postoperative follow up. Isr Med Assoc J 2000;2:111-4.
- 25. Azakie A, Russell JL, McCrindle BW, Van Arsdell GS, Benson LN, Coles JG, et al. Anatomic repair of anomalous left coronary artery from the pulmonary artery by aortic reimplantation: early survival, patterns of ventricular recovery and late outcome. Ann Thorac Surg 2003;75:1535-41.
- 26. Belli E, Roussin R, Ly M, Roubertie F, Le Bret E, Basaran M, et al. Anomalous origin of the left coronary artery from the pulmonary artery associated with severe left ventricular dysfunction: results in normothermia. Ann Thorac Surg 2010;90:856-60.
- Kristensen T, Kofoed KF, Helqvist S, Helvind M, Søndergaard L. Anomalous origin of the left coronary artery from the pulmonary artery (ALCAPA) presenting with ventricular fibrillation in an adult: a case report. J Cardiothorac Surg 2008;3:33.