# A simple technique for the management of bleeding from axillary cannulation site

Aksiller kanülasyon bölgesindeki kanamanın kontrolü için basit bir teknik

Deniz Göksedef, Suat Nail Ömeroğlu, Safa Göde, Ozan Onur Balkanay, Gökhan İpek

Departments of Cardiovascular Surgery, İstanbul University, Cerrahpaşa School of Medicine, İstanbul, Turkey

A simple technique for the management of bleeding from the axillary cannulation site is described. We present this technique due to the fact that bleeding usually occurs in side-arm graft technique from axillary artery cannulation site during cardiopulmonary bypass in aortic surgery patients.

Key words: Aortic surgery; axillary cannulation; bleeding; cardiopulmonary bypass.

Aksiller kanülasyon bölgesindeki kanamanın kontrolü için basit bir teknik tanımlandı. Bu teknik, aort cerrahisi hastalarında kardiyopulmoner baypas sırasında aksiller kanülasyonun yan kol greft tekniği yardımı ile yapıldığı zaman kanama görülebileceği gerçeği nedeniyle sunuldu.

Anahtar sözcükler: Aort cerrahisi; aksiller kanülasyon; kanama; kardiyopulmoner baypas.

The use of an axillary artery for arterial cannulation during cardiac surgery for surgical procedures such as aortic dissections, reoperations, arch surgery, and extensively diseased ascending aortas has been reported in the literature. However, direct cannulation of the artery may compromise arm perfusion during surgery. Therefore, some centers prefer an end-to-side anastomosis of a prosthetic graft to the axillary artery in the arm for axillary cannulation.

However, this method occasionally has the problem of bleeding from the suture line<sup>[3]</sup> or graft sweating during cardiopulmonary bypass (CPB). Nevertheless, this simple technique eliminates blood loss and keeps the spilled blood away from the surrounding surfaces.

## **SURGICAL TECHNIQUE**

To perform this technique, the axillary artery is dissected (Figure 1) and prepared for cannulation using the side graft method as has been previously described.<sup>[4]</sup> Then an 8 or 10 mm prosthetic graft is

anastomosed to the axillary artery in an end-to-side fashion (Figure 2). At this stage, it is critical to use a graft with minimum length to leave all synthetic graft inside the axillary groove at the end-to-side anastomosis. Next, an intracardiac/pericardial sump, which is attached to a cell saver system, is inserted into the groove (Figure 3), and with the graft and sucker tip inside, only the skin of the incision is closed with continuous sutures to create a closed space. This allows for the sucker to empty the space into the attached cell saver system (Figure 4). A gauze sponge or hemostatic agent, such as Surgicel (Ethicon, Inc., a Johnson & Johnson Company, Somerville, New Jersey, USA), is left inside the pocket, and the surgeon then checks the arterial line resistance with the perfusionist before starting the CPB.

## **DISCUSSION**

Although there is occasionally much more bleeding than expected from the axillary cannulation site, it



Available online at www.tgkdc.dergisi.org doi: 10.5606/tgkdc.dergisi.2013.7280 QR (Quick Response) Code Received: June 15, 2012 Accepted: September 24, 2012

Correspondence: Deniz Göksedef, M.D. İstanbul Üniversitesi Cerrahpaşa Tıp Fakültesi, Kalp ve Damar Cerrahisi Anabilim Dalı, 34098 Cerrahpaşa, İstanbul, Turkey.

Tel: +90 212 - 414 30 00 e-mail: denizgoksedef@yahoo.com

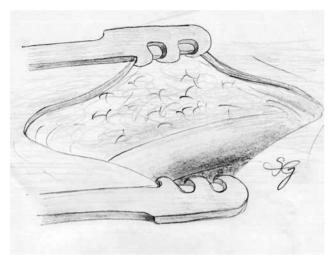

**Figure 1.** The axillary artery is exposed through a 6 to 8 cm incision below and parallel to the lateral two thirds of the clavicle.



**Figure 2.** When the end-to side anastomosis is sewn, the prosthetic part of the cannula graft must stay inside the groove. Afterwards, an intracardiac/pericardial sump is inserted into the groove.

is usually ignored. This bleeding occurs as a result of the heparinization and cooling of the patient. Graft sweating is another cause of the bleeding. Additionally, the mobility of the side graft sometimes leads to blood loss from the suture line. We have performed 22 operations of this type, and the average blood loss from the axillary groove as measured by the cell saver was 248±141 mL (range; 45-600 mL) in these operations.

The axillary cannulation via end-to-side anastomosis of a prosthetic graft to the axillary artery has several advantages. First, since the prosthetic

material is inside the groove, this method eliminates the blood loss from the anastomosis leakage and/ or the prosthetic graft sweating by sucking up the blood. Another advantage is that the leaking blood can be saved by the cell saver. Furthermore, the surgeon can monitor the amount of blood loss, which is often surprising, and the cell saver tubing can be transferred from the axillary groove to the pericardium and used as a sucker system during the controlled bleeding that takes place after the administration of protamine.

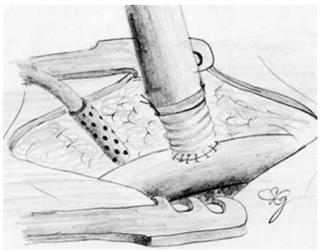

**Figure 3.** The intracardiac/pericardial sump is inserted into the groove. A gauze sponge or hemostatic agent can be used to cover the cannula and the suction tip.

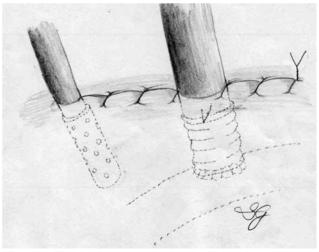

**Figure 4.** Finally, the groove is closed with continuous sutures to achieve a closed pocket. A final check of the resistance of the arterial cannula must be done in order to avoid external pressure to the axillary artery and the small portion of the prosthetic graft material.

## **Declaration of conflicting interests**

The authors declared no conflicts of interest with respect to the authorship and/or publication of this article.

#### **Funding**

The authors received no financial support for the research and/or authorship of this article.

## REFERENCES

1. Gulbins H, Pritisanac A, Ennker J. Axillary versus femoral cannulation for aortic surgery: enough evidence for a general

- recommendation? Ann Thorac Surg 2007;83:1219-24.
- Sinclair MC, Singer RL, Manley NJ, Montesano RM. Cannulation of the axillary artery for cardiopulmonary bypass: safeguards and pitfalls. Ann Thorac Surg 2003;75:931-4.
- 3. Loubani M, Parmar JM, Clowes NW, Abid Q. Use of saphenous vein graft in axillary artery cannulation. Ann Thorac Surg 2004;78:1838-9.
- 4. Sabik JF, Nemeh H, Lytle BW, Blackstone EH, Gillinov AM, Rajeswaran J, et al. Cannulation of the axillary artery with a side graft reduces morbidity. Ann Thorac Surg 2004;77:1315-20.