Piece of wood on the back after occupational accident

İş kazası sonrası sırtta odun parçası

Yener Aydın,¹ Bayram Altuntaş,¹ Hayri Oğul,² Atilla Eroğlu¹

Departments of ¹Thoracic Surgery, ²Radiology, Medical Faculty of Atatürk University, Erzurum, Turkey

A 38-year-old male patient presented with chest pain. A tree had fallen onto the patient. There were no neurological deficits. Preoperative anteroposterior radiography of the neck showed a radiolucent foreign body in the posterior paravertebral space (Figure 1a). Contrast-enhanced axial computed tomography scan showed a foreign body with air density in the posterior

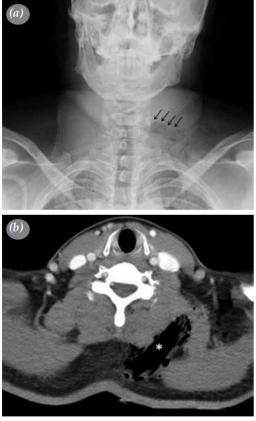

Figure 1. (a) Posteroanterior cervical radiograph and **(b)** computed tomography appearance of foreign body.

paravertebral space (Figure 1b). The patient underwent surgery under general anesthesia in the prone position (Figure 2a). Foreign body was removed with the appropriate surgical technique (Figure 2b). Thoracic surgeons may encounter interesting thoracic traumas. As in our case, patients may survive with minor complications despite severe trauma.^[1,2]



Figure 2. (a) Appearance of patient in prone position and (b) foreign body.



Available online at www.tgkdc.dergisi.org doi: 10.5606/tgkdc.dergisi.2016.11552 QR (Quick Response) Code Received: February 14, 2015 Accepted: April 23, 2015 Correspondence: Yener Aydın, MD. Atatürk Üniversitesi Tıp Fakültesi Göğüs Cerrahisi Anabilim Dalı, 25240 Erzurum, Turkey. Tel: +90 535 - 784 89 70 e-mail: dryeneraydin@hotmail.com

Declaration of conflicting interests

The authors declared no conflicts of interest with respect to the authorship and/or publication of this article.

Funding

The authors received no financial support for the research and/or authorship of this article.

REFERENCES

- Türk F, Özcan V, Yüncü G, Ekinci Y, Girgin S. Künt göğüs travması sonrası masif hemotoraksa neden olan izole sağ aurikula yırtığı. Turk Gogus Kalp Dama 2014;22:410-3.
- Boyacıoğlu K, Kayalar N, Özkaynak B, Yıldızhan İ, Erentuğ V. Penetran göğüs travması sonrasında kardiyak tamponad ile seyreden retrosternal hematom. Turk Gogus Kalp Dama 2014;22:689-90.