Case Report / Olgu Sunumu



The use of rivaroxaban in deep venous thrombosis associated with vena cava inferior agenesis

Vena kava inferior agenezisi ile ilişkili derin ven trombozunda rivaroksaban kullanımı

Ali Ahmet Arıkan¹, Selçuk Emre², Bayraktar Fatih Avni²

Institution where the research was done:

Mus State Hospital, Mus, Turkey

Author Affiliations:

¹Department of Cardiovascular Surgery, Derince Training and Research Hospital, Kocaeli, Turkey ²Department of Cardiovascular Surgery, Muş State Hospital, Muş, Turkey

ABSTRACT

Inferior vena cava agenesis is a rare anomaly which may result in deep vein thrombosis. There is no clear scientific evidence for the most effective therapeutic management, optimal duration, or the choice of anticoagulant therapy. Herein, we report an 18-year-old male case with deep vein thrombosis associated with inferior vena cava agenesis who was on rivaroxaban as a lifelong anticoagulation treatment for symptoms of venous stasis and the presence of heterozygotic thrombophilic mutations.

Keywords: Inferior, rivaroxaban, thrombophilia, vascular malformation, vein thrombosis, vena cava.

Inferior vena cava agenesis (IVCA) is a rare anomaly which may result in deep vein thrombosis (DVT). Its prevalence ranges from 0.0005 to 1% among the general population. [1] In the literature, there is no clear scientific evidence for the most effective therapeutic management, optimal duration, or the choice of anticoagulant therapy. [2-5] Herein, we report a young male case with DVT associated with IVCA who was prescribed rivaroxaban as a lifelong anticoagulation treatment for symptoms of venous stasis and the presence of heterozygotic thrombophilic mutations in the light of literature data.

ÖZ

İnferior vena kava agenezisi, derin ven trombozu ile sonuçlanabilen nadir bir anomalidir. En etkili tedavi yöntemi, optimum tedavi süresi ve antikoagülan seçimine ilişkin kesin bilimsel veri yoktur. Bu yazıda venöz staz semptomları ve heterozigot trombofilik mutasyonların varlığı nedeni ile yaşam boyu antikoagülasyon tedavisi olarak rivaroksaban verilen inferior vena kava agenezisi ile ilişkili derin ven trombozu olan 18 yaşında bir erkek olgu sunuldu.

Anahtar sözcükler: İnferior, rivaroksaban, trombofili, vasküler malformasyon, ven trombozu, vena kava.

CASE REPORT

A 17-year-old male presented to the emergency department with complaints of pelvic pain, swelling and pain in his legs, which started after a vigorous exercise session. His medical history revealed that he was a smoker without drug use or no history of chronic disease, surgery or immobilization and no familial history of thromboembolic events. Blood tests revealed leukocytosis and elevated D-dimer, lactate dehydrogenase, creatinine, kinase, and C-reactive protein levels. A venous Doppler ultrasound scan showed thrombosis in the

Received: December 09, 2018 Accepted: April 08, 2019 Published online: October 23, 2019

Correspondence: Ali Ahmet Arıkan, MD. Derince Eğitim ve Araştırma Hastanesi, Kalp ve Damar Cerrahisi Kliniği, 41900 Derince, Kocaeli, Turkey.

Tel: +90 262 - 317 80 00 e-mail: dr_aarıkan@hotmail.com

Cite this article as:

Arıkan AA, Emre S, Avni BF. The use of rivaroxaban in deep venous thrombosis associated with vena cava inferior agenesis.

Turk Gogus Kalp Dama 2019;27(4):583-585

right iliac vein and bilateral DVT in the femoral, popliteal, and crural veins. Computed tomography revealed the absence of inferior vena cava (IVC) and dilated collateral venous circulation (Figure 1). Echocardiography revealed no abnormalities of the cardiac chambers or cardiac functions. The hepatic veins were entering directly into the right atrium without IVC. Thoracic magnetic resonance imaging (MRI) showed IVCA, hepatic veins opening directly to the right atrium, dilated azygos/hemiazygos veins, tortuous collateral veins, and an aberrant right subclavian artery in combination with a common trunk of the right and left common carotid arteries. The dilated azygos vein was draining to the superior vena cava in the form of an arch. Heterozygotic

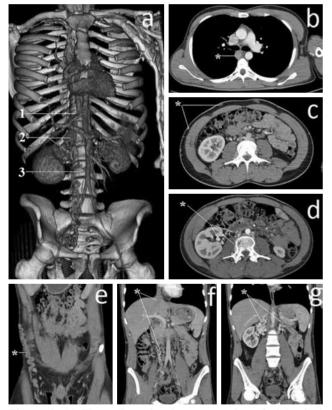

Figure 1. (a) Three-dimensional reconstruction of abdominal vasculature of the patient. (b) The large azygos vein; (c) multiple collateral vessels on abdominal wall, absence of IVC, (d) multiple collateral veins on the renal hilus, absence of IVC, large lumbar and spinal veins; (e) large collateral veins on right side of abdominal wall; (f) hepatic vein joining the right atrium, absence of IVC, tortuous collateral veins on retroperitoneum; (g) tortuous retroperitoneal veins draining the renal veins to azygos/hemiazygos veins.

1: Hepatic veins forming intrapericardial vena cava. 2: Tortuous collateral veins on the renal hilus. 3: The absence of abdominal IVC which should be placed right to the abdominal aorta; IVC: Inferior vena cava.

mutations were detected in plasminogen-activator inhibitor 1 (PAI-1) 4G/5G, β -Fibrinogen 455G/A, and GPIIIa L33P genes.

Conventional treatment with subcutaneous enoxaparin and warfarin was started. Pain and edema resolved after 10 days. In first three months of outpatient follow-up, he was re-admitted to the hospital, once following epistaxis with an international normalized ratio (INR) of 10 and two times due to subtherapeutic INR values. Warfarin dose was regulated to achieve an INR between 2 and 3 before discharge. Recurrent bilateral DVT in the femoral, popliteal, and crural veins was detected by Doppler ultrasound during his last hospitalization with an INR of 1.8. Based on these findings, we decided to switch the anticoagulant regimen to rivaroxaban (15 mg bid for the first 21 days, followed by 20 mg once daily). Following the six months of rivaroxaban therapy, complaints of tenderness over dilated veins on the abdominal wall and symptoms of mild post-phlebitic syndrome were noted. Repeated Doppler ultrasound showed no venous thrombosis of the lower extremities. Despite the absence of a sign of recurrent thrombosis on imaging studies and laboratory testing, dilatation of the collateral circulation of the abdominal wall and mild pretibial edema were considered as a result of stasis. Considering also the heterozygous mutations for thrombophilia, we decided to administer lifelong prophylaxis with rivaroxaban. Compression stockings were recommended. The patient had no recurrence after a 48-month follow-up without any adverse event related to rivaroxaban therapy.

DISCUSSION

Inferior vena cava agenesis, a rare anomaly which may cause significant morbidity, is associated with cardiac, vascular, pulmonary, or gastrointestinal malformations. [6] In our case, a thoracic MRI with a contrast agent showed an aberrant right subclavian artery in combination with a common trunk of the right and left common carotid arteries.

In the literature, the use of anticoagulation for short durations as three months in IVCA and DVT has been reported.^[7] However, recurrent DVT after discontinuation of anticoagulation is also frequent.^[2] It has been shown that IVCA may lead to dilation of azygos/hemiazygos veins, ascending lumbar veins, the paravertebral venous plexus, and epigastric veins in the abdominal wall to maintain the circulation of the lower extremities.^[1] An inadequate blood return through collaterals may result in stasis and increases

the venous blood pressure in the leg veins, thereby, facilitating DVT.^[1,7] Our case had heterozygotic mutations in PAI-1 4G/5G gene, which increases the risk for venous thromboembolism in patients with other thrombophilic disorders.^[8] Considering the signs of venous hypertension on physical examination and the presence of thrombophilic abnormalities, indefinite anticoagulation was recommended to our case.

Therapy with vitamin K antagonists is used in 99% of patients with IVCA and DVT.[4] Despite being used safely for DVT, there is a limited number of data on the use of rivaroxaban for DVT in IVCA. In a large review of Tufano et al.[9] including 175 cases of IVCA, only four cases were treated with rivaroxaban. One of these cases was switched from rivaroxaban therapy (20 mg/day) to vitamin K antagonists due to hemorrhage and another case (dose not reported) due to recurrent thrombosis. The remaining two cases were treated with pharmacomechanical thrombolysis followed by heparin and oral rivaroxaban therapy without complications or recurrence. Aday et al.[10] also presented a case with IVCA and DVT treated with pharmacomechanical thrombolysis, followed by an indefinite administration period of rivaroxaban at a dose of 20 mg daily. Khalafallah et al.[3] reported a case in which rivaroxaban at a dose of 15 mg orally twice daily was initiated after DVT recurred, despite the use of vitamin K antagonists. Pharmacomechanical thrombolysis as described by Aday et al.[10] and open venous thrombectomy with surgical veno-venous or veno-atrial bypass procedures as described by Sagban et al.[11] can be considered in the treatment of DVT in IVCA, although effective anticoagulation is the cornerstone of all therapeutic options. In our case, anticoagulation with rivaroxaban is used with freedom of recurrent DVT and without worsening of postphlebitic symptoms.

In conclusion, inferior vena cava agenesis should be considered in young patients with bilateral deep vein thrombosis. Patients should be investigated for other cardiovascular and hematological abnormalities. Uncommon genetic mutations related to hypercoagulability and signs of venous stasis are recognized as the major risk factors for deep vein thrombosis. In our case, long-term anticoagulation with rivaroxaban is recommended and used safely without any recurrent deep vein thrombosis.

Declaration of conflicting interests

The authors declared no conflicts of interest with respect to the authorship and/or publication of this article.

Funding

The authors received no financial support for the research and/or authorship of this article.

REFERENCES

- Gil RJ, Pérez AM, Arias JB, Pascual FB, Romero ES. Agenesis of the inferior vena cava associated with lower extremities and pelvic venous thrombosis. J Vasc Surg 2006;44:1114-6.
- Yugueros X, Alvarez B, Fernández E, Boqué M, Matas M. Compressive symptoms due to thrombosed or hypertrophic collateral circulation in infrarenal inferior vena cava agenesis. Ann Vasc Surg 2013;27:238.
- 3. Khalafallah AA, Renu S, Sharp C, Hannan T. Extensive venous thrombosis in a healthy young man with a short inferior vena cava syndrome treated successfully with rivaroxaban. BMJ Case Rep 2012;2012.
- Pozzi A, El Lakis MA, Chamieh J, Carbonell BB, Villa F. The typical presentation spectrum of deep vein thrombosis associated with inferior vena cava malformations. Thrombosis 2016;2016;4965458.
- Pulanić D, Ranković E, Vodanović M, Lušić M, Boban A, Zupancić Šalek S, et al. Extensive deep venous thrombosis in a young male patient as the first manifestation of a rare venous anomaly - inferior vena cava duplication: Case report. Acta Clin Croat 2017;56:338-43.
- Schierz IAM, Piro E, Giuffrè M, Pinello G, Corsello G. Dilated azygos arch mimicking an aortic arch anomaly during thoracic surgery. Early Hum Dev 2017;111:20-22.
- Parsa P, Lane JS, Barleben AR, Owens EL, Bandyk D. Congenital agenesis of inferior vena cava: a rare cause of unprovoked deep venous thrombosis. Ann Vasc Surg 2015;29:1017.e15-8.
- 8. Bezgin T, Kaymaz C, Akbal Ö, Yılmaz F, Tokgöz HC, Özdemir N. Thrombophilic gene mutations in relation to different manifestations of venous thromboembolism: a single tertiary center study. Clin Appl Thromb Hemost 2018;24:100-6.
- Tufano A, Cannavacciuolo F, Gianno A, Cerbone AM, Mangiacapra S, Coppola A, et al. Inferior vena cava agenesis and deep vein thrombosis in the young: a review of the literature and local experience. Semin Thromb Hemost 2017;43:827-35.
- Aday AW, Sobieszczyk PS, Beckman JA. Absent at birth: An unusual case of deep vein thrombosis. Circulation 2016:133:1209-16.
- Sagban TA, Grotemeyer D, Balzer KM, Tekath B, Pillny M, Grabitz K, et al. Surgical treatment for agenesis of the vena cava: a single-centre experience in 15 cases. Eur J Vasc Endovasc Surg 2010;40:241-5.